



DEPARTMENT OF PATHOLOGY

LADY HARDINGE MEDICAL COLLEGE & SMT. S.K. HOSPITAL, NEW DELHI

CYTOLOGY REPORT FORM

Name of Patient Ayan Sex Male Age 3yr Regd. No. 22381
Hospital KSCM Ward U2 day care Dr. In-Charge Dr V. Singh
Case No 1455 Smear No F-3292-93/24
Received on 24/9/24 Reported on 24/9/24

Investigation asked for :-

CSF for Malignant cytology

Report :- Gross : Received 400 µl of clear fluid.
TLC = zero cells/mm³

M/E :- Cytospin smears are acellular.

Only occasional RBCs are seen on wet mount.

Jay
Dr Jyoti Garg
Asst Prof
24/9/24

किया गया उपचार / Treatment Given :

1. TTM

छुट्टी के समय परामर्श / Advise on Discharge :

1. ~~Tab 6mp 50mg~~

M	T	W	Th	F	S	S
1	1	1	1	1	-	-

2. ~~Tab Mex 2.5mg + 1/2 tab on every wed to be skipped this week~~

3. ~~Syr Septan (40/200) 5ml BD~~ ^{Sat} _{Sun}

4. ~~Tabd mp 1 phloxithidine MW LA @ 15~~

5. NIV on 13/07/24 60% memo @ day late

छुट्टी के बाद ओ.पी.डी. में / पर सुबह 9.00 बजे कमरा नं. में आएंगे।

छुट्टी के बाद wed स्पेशल क्लिनिक में 2.00 बजे कमरा नं. 200 में आएंगे।

अगला टीकाकरण तारीख

वरिष्ठ रेजिडेंट चिकित्सक के हस्ताक्षर
Signature of Senior Resident


कनिष्ठ रेजिडेंट चिकित्सक के हस्ताक्षर
Signature of Junior Resident

DEPARTMENT OF PATHOLOGY

LADY HARDINGE MEDICAL COLLEGE & SMT. S.K. HOSPITAL, NEW DELHI

CYTOLOGY REPORT FORM

Name of Patient Ayan Sex Male Age 3yr Regd. No 22381

Hospital KSCN Ward U P.M.O.C. Dr. In-Charge Dr. V. Singh

Case No 1376 Smear No F-1312-13/24

Received on 10/9/24 Reported on 10/9/24

Investigation asked for :-

CSF for malignant cytology (F-1312-13/24)

Report :- Gross - Received 500 ml of clear fluid.

TLC - 03 cells/ml

DLC - Lymphocytes 50%, Monocytes 50%

Microscopy - Smears show few monocytes and lymphocytes.

No blast seen in the smears examined.

Dr. Tejendra Singh
Asst. Professor
10/9/24

22/4/24



Lady Hardinge Medical College and Smt S K Hospital
Connaught Place, New Delhi-110001

DISCHARGE SUMMARY

UHID : 20240098738
Patient Name: Mr. AAYAN
Age / Sex: 3 Years 0 Months 0 Days 0 Hours / Male
S/O : SHADAM
Billing Type : General
IPD Admission ID : 202417796
Treating Doctor: Dr. VIKRANT KAUSHAL
Mobile No: *****664
Date of Admission: 22/04/2024 10:42:06 AM
Operation Date:
Date of Discharge : 22/04/2024 12:45:00 PM
Address : A-1 UTTAM NAGAR , DELHI, INDIA
Surgeon :
Procedure :
Consulting Doctor : Dr. VIKRANT KAUSHAL

Department: Radiation Oncology
Unit: Oncology
Ward: Radiation Oncology
MLC Patient: NO
Discharge Type: Normal Discharge
Bed No: F

Drug Allergy :-

Asst.Surgeon :

Operative Findings :

Diagnosis : B CELL ALL (ADMITTED FOR CHEMOTHERAPY)
ICD Code: C91
Admitted For: chemotherapy
Physical Findings: General Exam :- GC FAIR, VITALS STABLE
Condition During Discharge : patient tolerated chemotherapy well and is stable on discharge

Brief Summary of the Case: B CELL ALL
DUE FOR CHEMOTHERAPY

Category	Test Name	Observation
Note :	CBC -WNL LFT-WNL KFT-WNL	0

Treatment Given :

Note :	INJ VINCRISTINE 0.9MG IV	AS PER PEDIATRICIAN
--------	--------------------------	---------------------

Advice on Discharge:

To come For follow up in Routine OPD on & Time

In specialist Clinics on & Time

Senior Resident

Signature Treating Doctor

Dr. VIKRANT KAUSHAL

22/04/2024 12:45:00 PM

Date & Time

डॉ. रामाशिश कुमार / Dr. Ramashish Kumar
वरिष्ठ रेजिडेंट / Senior Resident
विकिरण कैंसर विज्ञान विभाग
Deptt. of Radiation Oncology
से.प्र.मे.का. एवं सीनरी सु.सु. अस्पताल, नई दिल्ली-1
LHMC & Smt. S.K. Hospital, New Delhi-1

12/1

Adm + 1 Radiat

ono

Positive
 Diff. Morph. Count

WBC	2.82	[10 ³ /uL]	
RBC	3.68	[10 ⁶ /uL]	4060
HGB	10.4	[g/dL]	10.62
HCT	31.3	[%]	
MCV	85.1	[fL]	
MCH	28.3	[pg]	
MCHC	33.2	[g/dL]	
PLT	20	[10 ³ /uL]	42.7
RDW-SD	53.0	[fL]	
RDW-CV	17.1	[%]	
PDW	----	[fL]	
MPV	----	[fL]	
P-LCR	----	[%]	
PCT	----	[%]	
NRBC	0.01	[10 ³ /uL]	0.4 [%]
NEUT	0.19	[10 ³ /uL]	6.8 [%]
LYMPH	1.34	[10 ³ /uL]	47.5 [%]
MONO	1.29	[10 ³ /uL]	45.7 [%]
EO	0.00	[10 ³ /uL]	0.0 [%]
BASO	0.00	[10 ³ /uL]	0.0 [%]
IG	0.03	[10 ³ /uL]	1.1 [%]
RET		[%]	[10 ⁶ /uL]
IRF		[%]	
LFR		[%]	
MFR		[%]	
HFR		[%]	
RET-He		[pg]	
IPF		[%]	
WBC-BF		[10 ³ /uL]	
RBC-BF		[10 ⁶ /uL]	
MN		[10 ³ /uL]	
PMN		[10 ³ /uL]	
TC-BF#		[10 ³ /uL]	

0.55 ug/L

0.4 [%]
 6.8 [%]
 47.5 [%]
 45.7 [%]
 0.0 [%]
 0.0 [%]
 1.1 [%]

RET

PLT-F



RBC

PLT



WBC IP Message
 Neutropenia
 Monocytosis
 Leukocytopenia
 Blasts/Abn Lympho?
 Atypical Lympho?

RBC IP Message

PLT IP Message
 PLT Abn Distribution
 Thrombocytopenia

-MIDDLE	N	N
-INFERIOR	N	N
UNCINATE	N	N
CRISTA GALI	N	N

	RIGHT	LEFT
OSTEOMEATAL COMPLEX	Patent	Patent

	DEVIATION	CONVEXITY	SPUR
NASAL SEPTUM	-	-	-

	I	II	III	IV
KERO'S	B/L			
DELANO'S	B/L			

Bony landmarks	INTACT	DEHISCENT
BASAL LAMELLAE	+	
NASOLACRIMAL DUCT	+	
LAMINA PAPYRACEA	+	

- Note is made of few subcentimetric discrete homogenously enhancing lymph nodes in bilateral level II and III, largest measuring 6 mm in left level II.

- Note is made of subcutaneous fat thickening seen in (R) cheek region, & mild thickening of masseteric fascia - likely inflammatory.

IMPRESSION: Present CECT head and PNS study reveals: No significant abnormality.


Consultant


Senior resident- Dr Nidhi

Style of B-cell ALL, IP-Day 8th

Rack: 11

Position: 2

Doctor:

Sex:

Birth:

Nickname: XN-1500-1-R

34/3426

Ward:

ple Count

Positive

Diff. Morph. Count

WBC	2.30	$10^3/\mu\text{L}$
RBC	3.25	$10^6/\mu\text{L}$
HGB	8.8	g/dL
HCT	27.5	%
MCV	84.6	fL
MCH	27.1	pg
MCHC	32.0	g/dL
PLT	10	$10^3/\mu\text{L}$
RDW-SD	47.5	fL
RDW-CV	15.7	%
PDW	----	fL
MPV	----	fL
P-CCR	----	%
PCT	----	%
NRBC	0.01	$10^3/\mu\text{L}$
NEUT	0.05	$10^3/\mu\text{L}$
LYMPH	7.15	$10^3/\mu\text{L}$
MONO	0.10	$10^3/\mu\text{L}$
EO	0.00	$10^3/\mu\text{L}$
BAZO	0.00	$10^3/\mu\text{L}$
IG	0.00	$10^3/\mu\text{L}$
RET	0.53	%
IRF	19.8	%
LEP	29.2	%
MFR	16.7	%
HFR	3.1	%
RET-He	37.7	pg
IPF	----	%

WBC-BF	$10^3/\mu\text{L}$
RBC-BF	$10^6/\mu\text{L}$
MN	$10^3/\mu\text{L}$
PMN	$10^3/\mu\text{L}$
TC-BF#	$10^3/\mu\text{L}$

WBC IP Message
Neutropenia
Leukocytopenia
Blasts/Abn Lympho?
Atypical Lympho?

RBC IP Message
Anemia
RET Abn Scattergram

PLT IP Message
PLT Abn Distribution
Thrombocytopenia

WDF

WNR

platelet severe thrombocytopenia
(10,000/ μL)

Blacks - 12, N - 05
Lymphocytes - 132,
Mono - 01.

NOTE: The DIC is counted for 200 cells

138 μL

RBC

PLT

RBC - Mid. anisocytosis - predominantly normocytic normochromic RBC.

th. Deepened on smear with presence of blasts on smear which have high N:C ratio, ~~Scant~~ 2-3.5 times the size of small mature lymphocytes, Scant agranular cytoplasm & round nuclei few of which show indentations, loose chromatin & prominent nucleoli.





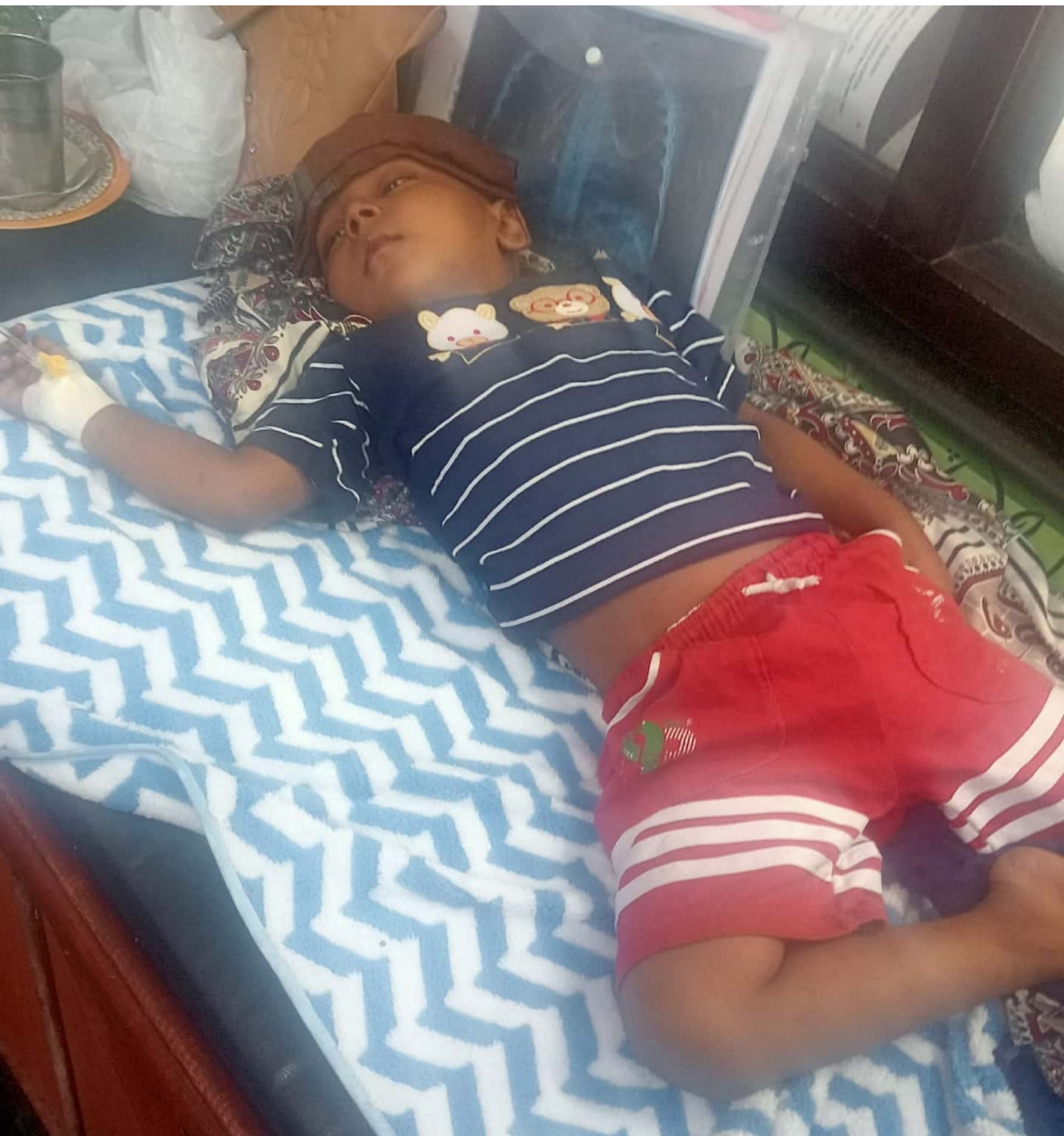

BACHPAN CARE ORGANIZATION

YOUR CONTRIBUTION, MANY SOLUTION

B-360, Jaitpur, Extension, Badarpur, New Delhi - 110044

E-mail: into@bachpancareorganization.org | Web: bachpancareorganization.org

Ref. No.

Date

8-10-24

सेवा में

संस्थापक महोदय

बचपन केयर ऑर्गेनाइजेशन

महोदय,

मैंरा बच्चा अयान जिसका बलाज कलकती
 शरण अस्पताल में चल रहा है। मैंने बच्चे
 को लंडन केरत है मैंने बच्चे की परेशानी
 पछती था रही है। मैंने बच्चे के अलाज में
 मदद की है। हमारा इस परिवार जिवन
 भर आपका अमारी एडवज हम माफिक
 आप से मारीत है बली कारण अपने
 बच्चे अयान को मदद नहीं कर पा रहे है।
 कृपा करके अस्पताल में अयान को प्रेसकाग
 करने बिना करला है अपने बच्चे के लिए अपनी
 मदद करें।

— धाया —

